

BOVINE SKULL

Petr Sláma

View from the left side



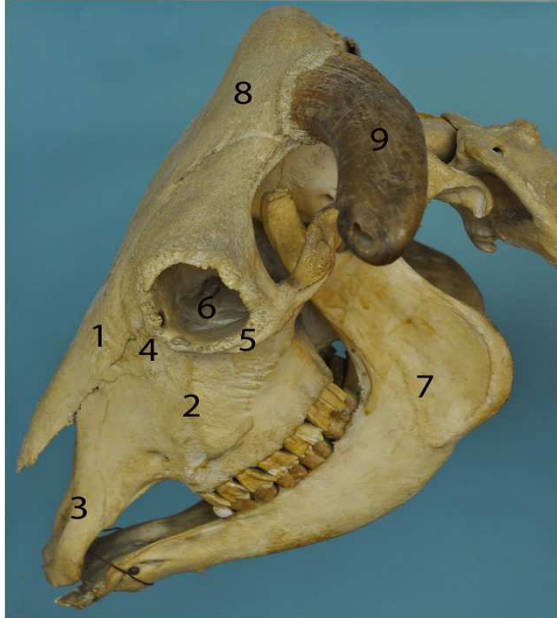

- 1 - nasal bone
- 2 - maxilla
- 3 - incisive bone
- 4 - lacrimal bone
- 5 - zygomatic bone
- 6 - lacrimal sac
- 7 - mandible
- 8 - frontal bone
- 9 - horn (cornual process of the frontal bone)

View from the dorsal side



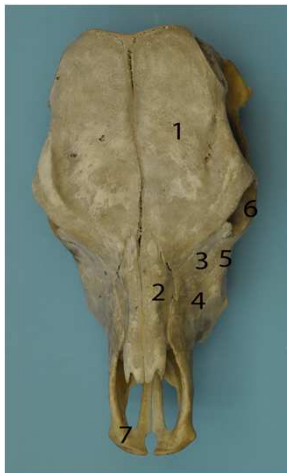

- 1 - frontal bone
- 2 - nasal bone
- 3 - lacrimal bone
- 4 - maxilla
- 5 - zygomatic bone
- 6 - lacrimal sac
- 7 - mandible

View from the ventral side



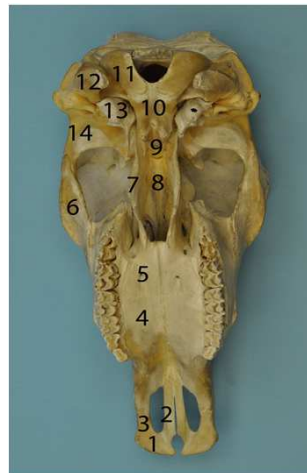

- 1 - body of the incisive bone
- 2 - palatine process of the incisive bone
- 3 - nasal process of the incisive bone
- 4 - maxilla
- 5 - palatine bone
- 6 - zygomatic bone
- 7 - pterygoid
- 8 - vomer
- 9 - sphenoid
- 10 - body of the occipital bone
- 11 - occipital condyle
- 12 - paracondylar process of the occipital bone
- 13 - tympanic bulla
- 14 - articular tuberosity

Hyoid bone



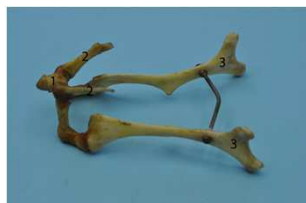

- 1 - basihyoid bone
- 2 - thyrohyoid
- 3 - stylohyoid